

## Asian Journal of Research in Surgery

5(2): 14-17, 2021; Article no.AJRS.66437

# Acute Intestinal Invagination in Grelic Leiomyoma (Case Report)

Mounir Bouali<sup>1</sup>, El Batloussi Yousra<sup>2\*</sup>, Abdelillah El Bakouri<sup>1</sup>, Fatimazahra Bensardi<sup>1</sup>, Khalid El Hattabi<sup>1</sup> and Abdelaziz Fadil<sup>1</sup>

<sup>1</sup>Department of Visceral Surgical Emergencies, Faculty of Medicine and Pharmacy, University Hospital Center Ibn Rochd, Hassan II University, Casablanca, Morocco.

<sup>2</sup>Department of General Surgery, Faculty of Medicine and Pharmacy, University Hospital Center Ibn Rochd, Hassan II University, Casablanca, Morocco.

#### Authors' contributions

This work was carried out in collaboration among all authors All authors read and approved the final manuscript.

### **Article Information**

Editor(s):

(1) Professor. José Francisco de Sales Chagas, São Leopoldo Mandic Medical School, Brazil.

Reviewers:

(1) Nirmal K Mohakud, KIIT University, India.

(2) Ibrahim Ali Ibrahim, Assiut University, Egypt. (3) Renat Latipov, Research Institute f Virology, Uzbekistan.

Complete Peer review History: http://www.sdiarticle4.com/review-history/66437

Case Study

Received 14 January 2021 Accepted 20 March 2021 Published 31 March 2021

## **ABSTRACT**

Acute intussusception in adults is rare and has certain peculiarities that make this condition so interesting. It is of various etiologies. It is indicative of an underlying pathology in more than 85% of cases. We report the case of intussusception secondary to a rare etiology "small bowel leiomyoma".

Keywords: Intussusception; obstruction; leiomyoma of the small bowel.

#### 1. INTRODUCTION

Acute intussusception was first described by Barbette in 1674 [1]. It is the leading cause of occlusion in infants, it occurs most in a benign

pathology [2,3]. It is a rare clinical entity in adults where it represents only 1% of intestinal obstructions and 5% of all intussusception [4] with an organic cause in 70% to 90% with in particular 65% of neoplastic causes [4,5].

<sup>\*</sup>Corresponding author: E-mail: elbatloussiyousra@gmail.com;

Consequently, in adults, treatment is surgical based on intestinal resection, although there is still an open debate regarding the need or not for a prior reduction of the intestinal tract [6-8]. We report the case of acute intussusception in grelic leiomyoma in a young patient admitted to the emergency room for acute intestinal obstruction.

#### 2. CASE PRESENTATION

A 24-year-old, male, without any particular pathological previous, chronic smoking, admitted for generalized abdominal pain evolving for 4 days associated with a cessation of materials and gas with vomiting, without externalized digestive hemorrhages. All of this evolving in a context of apyrexia and preservation of the general condition. The admission examination revealed a conscious patient who was hemodynamically and respiratory stable, with normal stained conjunctiva. Abdominal examination showed a distended abdomen, tympanic on percussion without palpable masses, free hernial orifices. On rectal examination: empty rectal bulb. The plain abdomen radiography as revealed hailic hydroaeric levels. Abdominal CT scan performed: presence in the periumbilical line of a slender loop which invaginates in the other producing a cockade aspect with significant distension of the

invaginated loop 58mm in diameter (Fig. 1), discreet wall thickening of 8mm without any enhancement defect. Collapsed colon.

In the balance sheet: Hb at 12.5 g/dl GB at 22,260 element/mm3 PLQ 304000 element/mm3, hydroelectrolytic balance without anomalies.

Patient was operated on urgently, having benefited from a 1m hail resection, from 1 m10 of the ADJ with end-to-end hailstones anastomosis with drainage of the CDS of Douglas by DR, the exploration showed a small intussusception on the hail mass, with intestinal necrosis (Fig. 2). The postoperative consequences were simple, patient having resumed transit on postoperative day 3, declared discharging on day 5 of the operation.

The anatomopathological study of the resection piece revealed an 8cm spindle cell tumor of submucosal development, complete excision, without vascular emboli or peri-nervous sheath.

The immuhistochemical study shows expression of AML (actine muscle lisse), desmin and absence of expression of CD34, CD117 and PS100. This immunohistochemistry aspect is compatible with a small bowel leiomyoma.

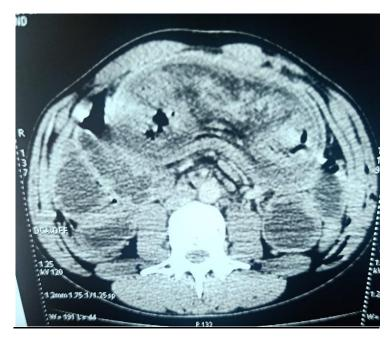

Fig. 1. Axial CT of the abdomen shows the presence of a bowel-within-bowel, characteristic for intussusception

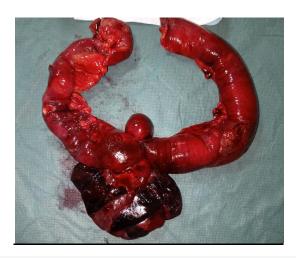

Fig. 2. Bowel mass causing intussusception, with bowel necrosis

#### 3. DISCUSSION

Intussusception is defined as the telescoping of an intestinal segment into the underlying segment. It is much more common in children but rare in adults. It is often secondary either to a benian or malianant tumor (50 to 90% of cases). or to inflammatory lesions (appendicitis, Meckel's diverticulitis), or to cicatricial adhesions. In the small intestine, these are most frequently benign tumors, unlike the colonic site, where most often they are malignant tumors. Leiomyomas preferentially sit on the stomach (40%), jejunum (20%), ileum and rectum (14.3% each), duodenum (8.9%) and esophagus (2.86 %) [9]. Their development can be done extraluminal (65%), intramural (16%), dumbbell (11%) and intraluminal (8%) [10]. The age of the patients is around the fifth decade with no gender predominance (1). In our case, it was a 24-yearold, but it can occur at any age [11,12]. The way in which this tumor is revealed is variable, sometimes creating a surgical abdomen picture straight away. Gastrointestinal bleeding and abdominal pain are the most common symptoms in more than 40% of cases [13-15]. Bowel obstruction may be the mode of disclosure [16,17]. The diagnosis is difficult and most often done intraoperatively, favoring diagnostic delay; emergency computed tomography is the test of choice in adults [18]. It helps distinguish intussusception from other causes of intestinal obstruction. Sometimes it helps identify the causative lesion.

The surgical intervention must be systematic in adults, by performing an intestinal resection removing the cause without attempting to

disinvaginate in the case where the presence of a malignant tumor is suspected [3,4], where the resection must be large, for carcinological purposes or in the event of irreversible intestinal necrosis. In cases where the diagnosis is made early, at a stage without intestinal ischemia or necrosis, the first reduction is warranted.

The laparoscopic approach of a hail intussusception can be performed immediately if the preoperative imaging suggests the existence of a benign cause and if the patient is seen early [19].

The pathological study is necessary for diagnostic confirmation and must be supplemented by immunohistochemical study.

The prognosis is related to the length of time, the extent of the lesions and the nature of the cause [20].

#### 4. CONCLUSION

Intussusception can support any segment of the digestive tract. Rare in adults, often due to a secondary cause which remains difficult to diagnose. The CT scan is the ideal test to make the diagnosis. The treatment is surgical. Intussusception in the small intestine is most often of a benign cause. If the diagnosis is made early, the intussusception can be treated laparoscopically.

#### **CONSENT AND ETHICAL APPROVAL**

As per international standard or university standard guideline patients consent and ethical

approval has been collected and preserved by the authors.

#### **COMPETING INTERESTS**

Authors have declared that no competing interests exist.

#### REFERENCES

- De Moulin D, Paul Barbette MD. A 17<sup>th</sup> century Amsterdam author of best-selling textbooks. Bull Hist Med. 1985;59:506-14.
- Huang BY, Warshauer DM. Adult intussusception: Diagnosis and clinical relevance. Radiol Clin North Am. 2003;41: 1137—51.
- Haas EM, Etter EL, Ellis S, Taylor TV. Adult intussusception. Am J Surg. 2003; 186:75-6.
- Brooks A, Bebington BD, Lucas S, Oettle GJ. Intussusception caused by blunt abdominal trauma. Trauma. 1999;47: 156-7.
- Youssef S, Jaidane M, Sakhri J, Belltaifa D, Kehila M. Invagination intestinale après vagotomie chez l'adulte. Ann Chir. 2001; 126:786-8.
- Eisen LK, Cunninghan JD, Aufes AH. Intussusceptions in adults: Institutional review. J Am Coll Surg. 1999;188:390-5.
- Begos DG, Sandor A, Modlin IM. The diagnosis and management of adult intussusception. Am J Surg. 1997;173:88-94.
- Bai J, Qi QR, Li Y, Day R, Makhoul J, Magness RR, et al. Estrogen receptors and estrogen-induced uterine vasodilation in pregnancy. International Journal of Molecular Sciences. 2020;21(12):4349.
- 9. Chou FF, Eng HL, Sheen-Chen SM. Smooth muscle tumours of the

- gastrointestinal tract: Analysis and prognostic. Surgery. 1996;119(2):171–7.
- Burgos AA, Martinez ME, Jaffe BM, et al. Maingot's abdominal operations. USA: Appleton and Lange. 1997;2:116.
- 11. Ameh EA, Shehu SM, Rafindadi AH, Nmadu PT. Small intestinal leiomyoma in childhood: A case report. West Afr J Med. 2002;21(2):157-8.
- Tervit GJ, Foster AL. Leiomyoma of the small intestine in an 11-yeart-old boy. Eur J Pediatr Surg. 1997;7(1):44.
- Blanchard DK, Budde JM, Hatch GF, et al. Tumors of the small intestine. World J Surg. 2000;24(4):421–9.
- Sosada K, Zurawinski W, Makarska J, et al. Diagnostic difficulties in rare causes of gastrointestinal bleeding. Wiad Lek 2005; 58(1-2):134–6.
- 15. Federov VD, Kubyshkin VA, Korniak BS, et al. Leiomyomas of smallbowel. Khirurgiia (Mosk). 1999;8:4–7.
- Sunamak O, Karabicak I, Aydemir I, et al. An intraluminal leiomyoma of the small intestine causing invagination and obstruction: A case report. Mt Sinai J Med. 2006;73(8):1079–81.
- Beltran MA, Cruces KS. Primarytumors of jejunum and ileum as a cause of intestinal obstruction: A case control study. Int J Surg. 2007;5(3):183–91.
- Eisen LK, Cunningham JD, Aufses Jr AH. Intussusception in adults: Institutionalreview. J Am Coll Surg. 1999; 188:390-5.
- Habib E, Elhadad A. Triple invagination jéjunojéjunale découverte et traitée sous cœlioscopie. J Chir. 1997;134:133-6.
- 20. Zeebregts CJ, Prevo RL, Klaase JM. Jejunojejunal intussusception secondary to adenocarcinoma. Am J Surg. 2004;187: 450-1.

© 2021 Bouali et al.; This is an Open Access article distributed under the terms of the Creative Commons Attribution License (http://creativecommons.org/licenses/by/4.0), which permits unrestricted use, distribution, and reproduction in any medium, provided the original work is properly cited.

Peer-review history:

The peer review history for this paper can be accessed here: http://www.sdiarticle4.com/review-history/66437